Patient: St. G., 29 Jun 2016 19:27, 36 Jahr.

Integralanalyse



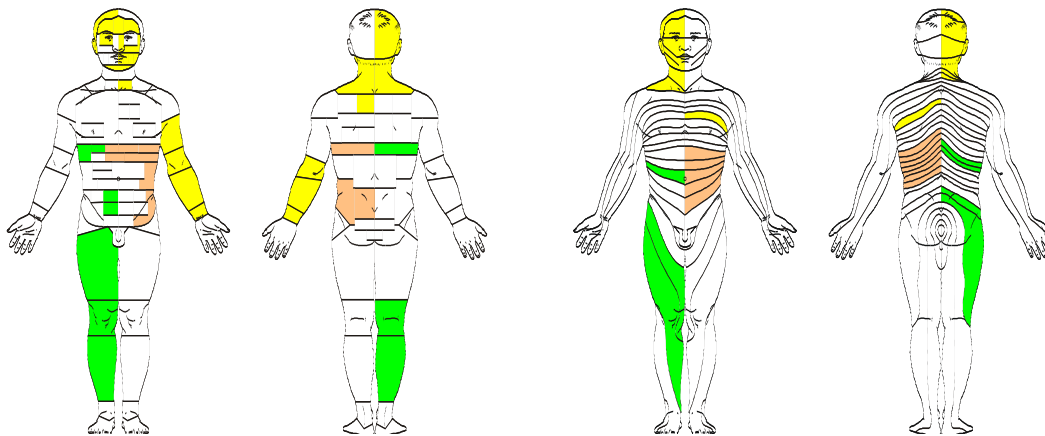

Potentielle Fokalorgane

Analyse segmentarer Innervation



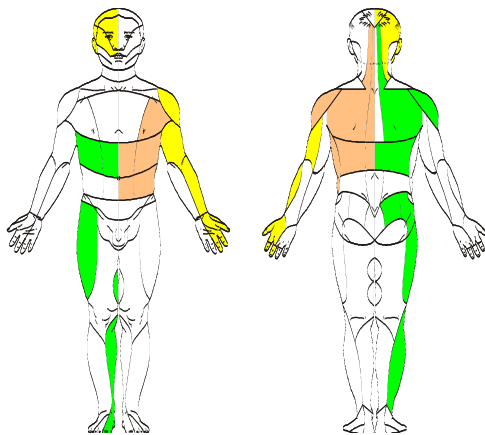

Analyse kutaner Innervation

Patient: St. G., 29 Jun 2016 19:34, 36 Jahr.

Integralanalyse



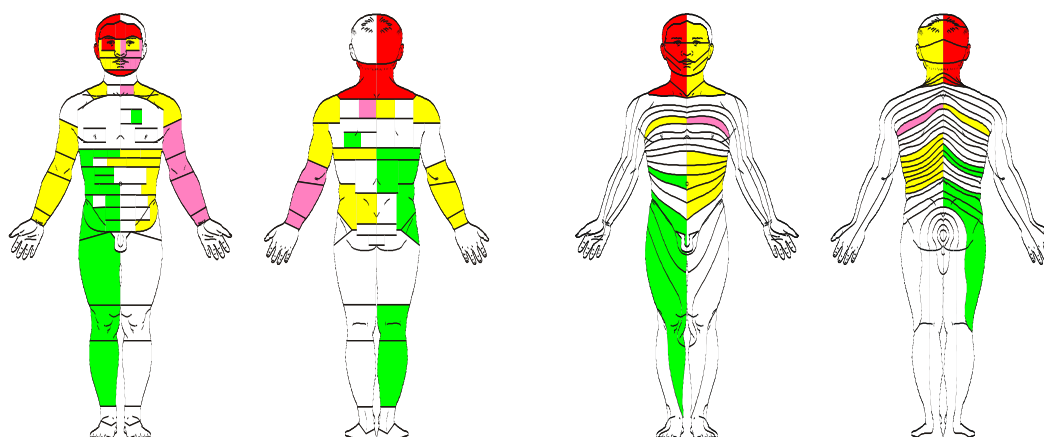

Potentielle Fokalorgane

Analyse segmentarer Innervation



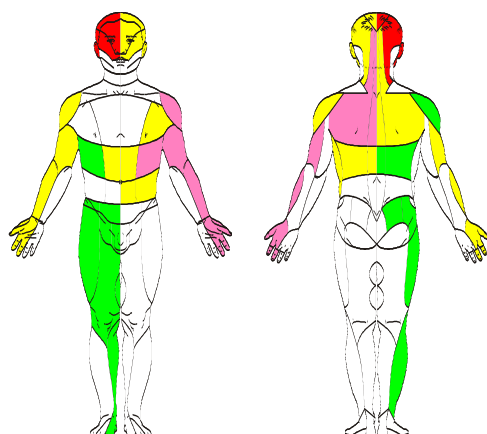

Analyse kutaner Innervation

Patient: St. G., 29 Jun 2016 19:41, 36 Jahr.

Integralanalyse



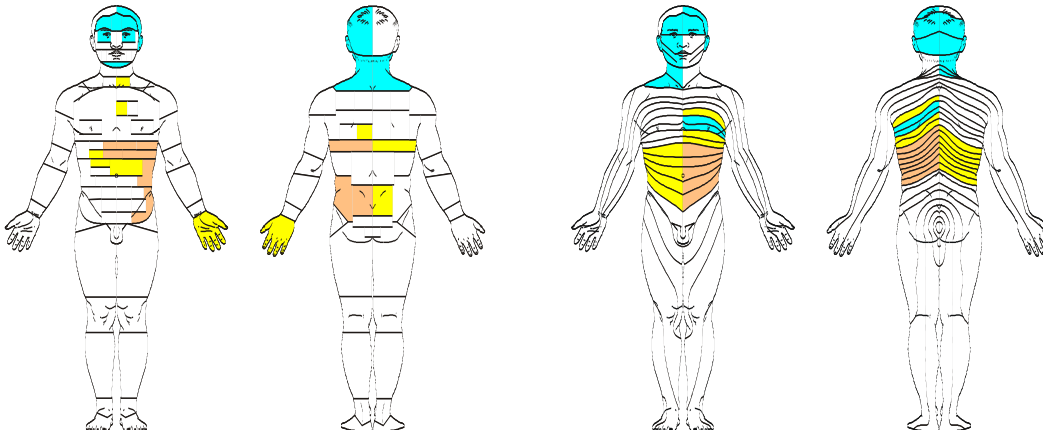

Potentielle Fokallorgane

Analyse segmentarer Innervation



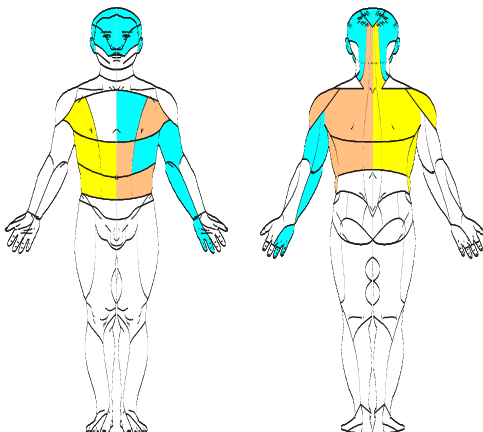

Analyse kutaner Innervation